REVERSO SILVER  
DENTE 27  
RETRATAMIENTO



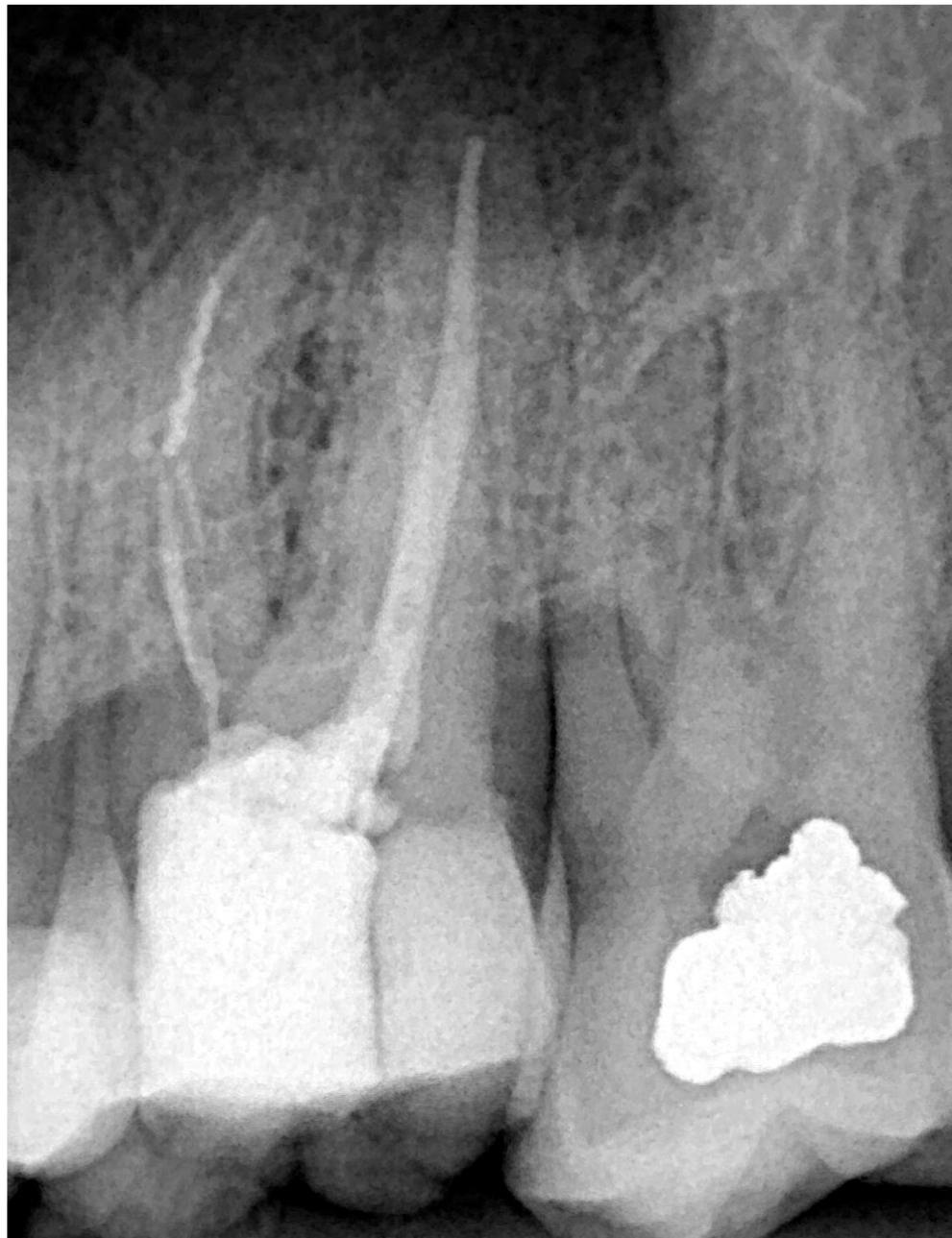

Radiografía preoperatoria



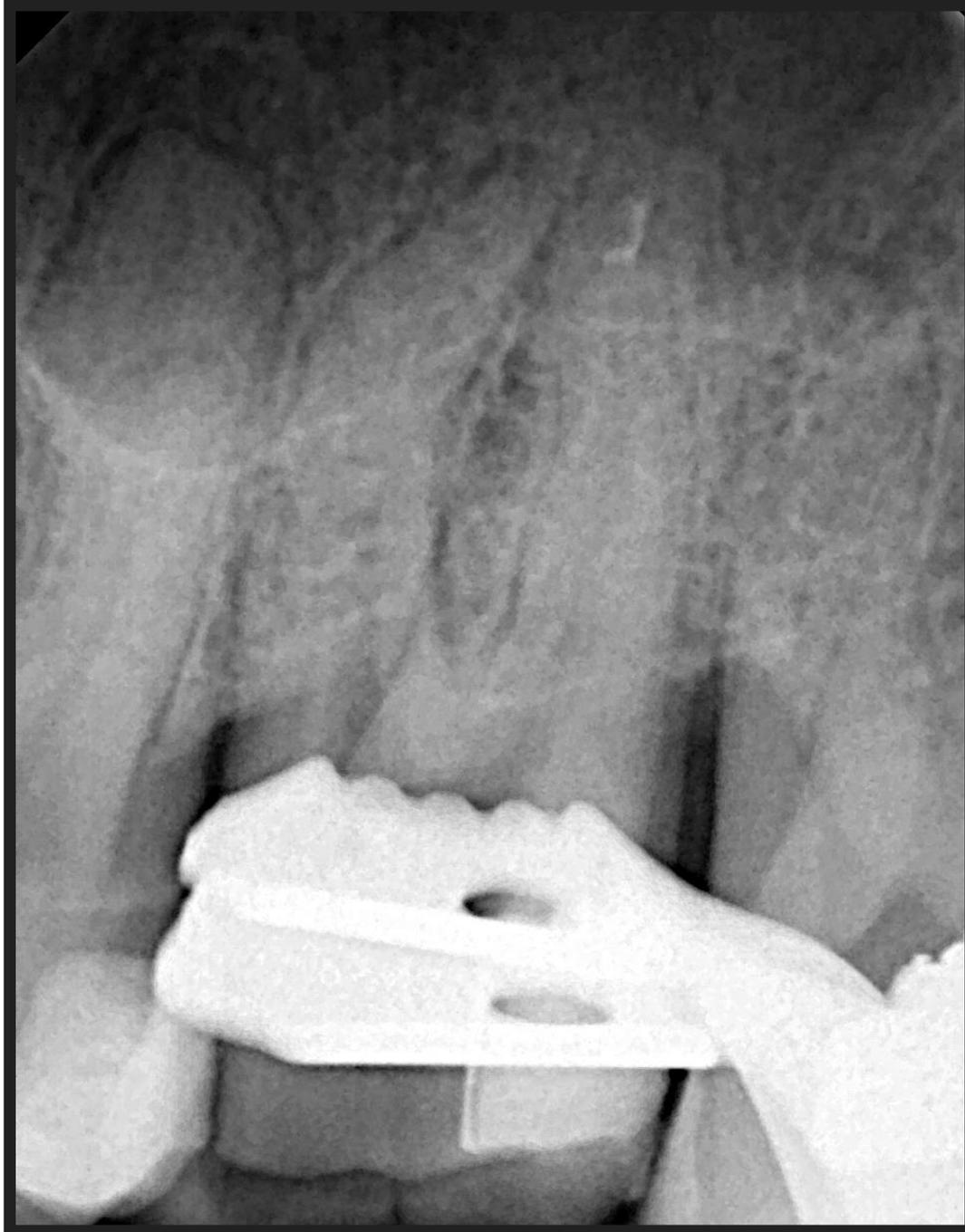

Radiografía desobturadora



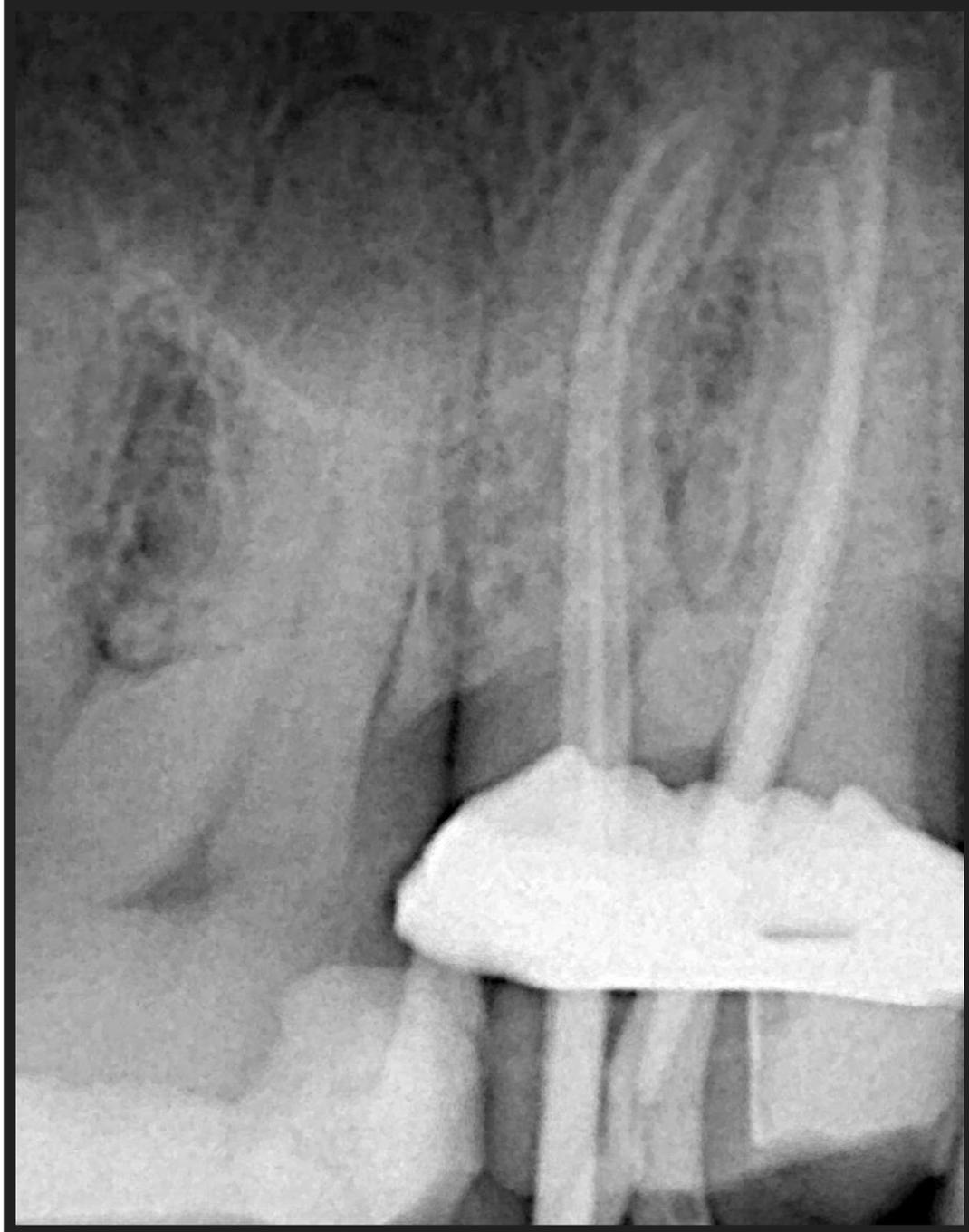

Radiografía de cono maestro



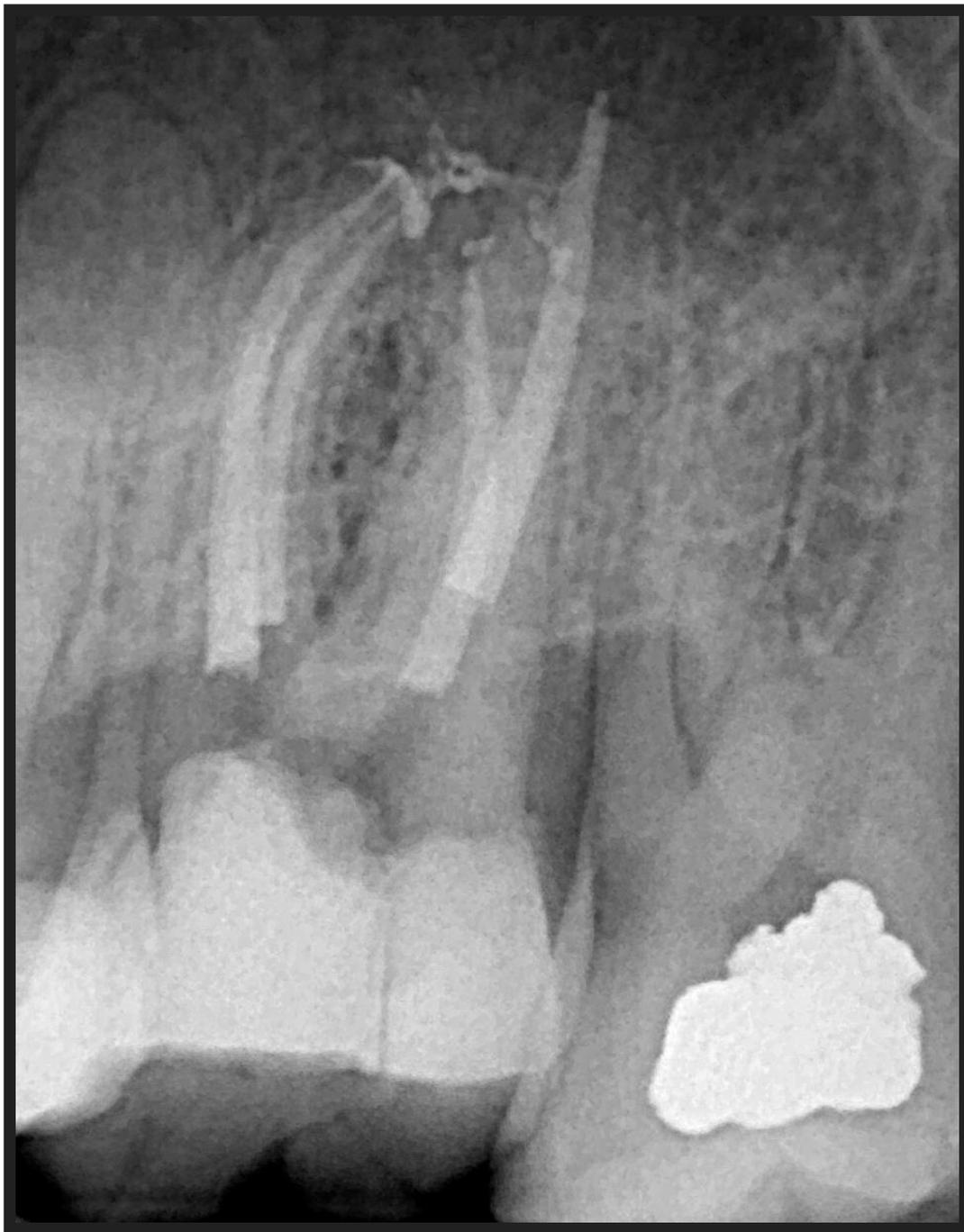

Radiografia postoperatoria